# FLUID IN THE MIDDLE EAR: O.M.E.

James Loock Division Otorhinolaryngology Faculty of Health Sciences Tygerberg Campus University of Stellenbosch



#### WHAT IS OME?: OME PSEUDONYMS:

OTITIS MEDIA WITH EFFUSION
MIDDLE EAR EFFUSION
"GLUE EARS"
SEROUS OTITIS MEDIA
SECRETORY OTITIS MEDIA
CATARRHAL OTITIS MEDIA

# Aeration/ventilation of the middle ear:

Need for air supply
Role of E.T.
Role of mastoid air cells

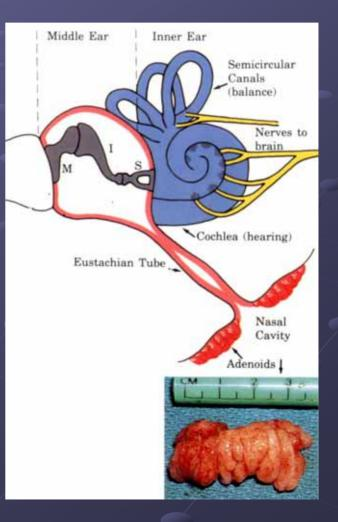

#### Causes of E.T. dysfunction:

Children: "normal" Children with very high incidence: Cleft palate Down's Adults: be suspicious: URTI Sinusitis Nasopharyngeal carcinoma Radiotherapy

# Nasopharyngeal carcinoma:

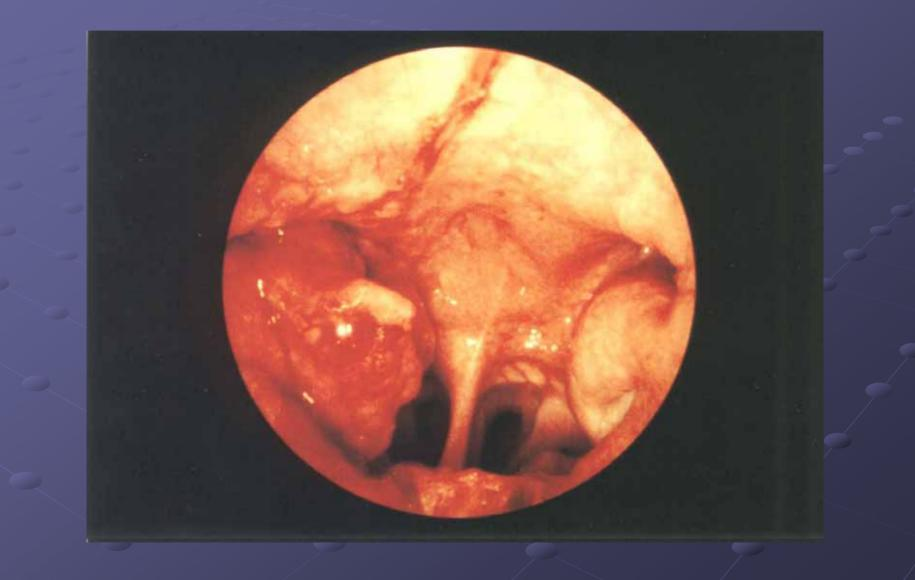

#### **Clinical presentation OME:**

**HISTORY:** "Silent" in children Moderate conductive hearing loss • Pulling on ears Oysequilibrium Adults complain bitterly of "blocked" feeling

#### Clinical presentation OME:

**EXAMINATION:** Difficult to see, subtle! •? "The most difficult otoscopic diagnosis!" Difficulties of examining a child Importance of NOT making the child cry! Getting your equipment right Pneumatic otoscopy Tympanometry

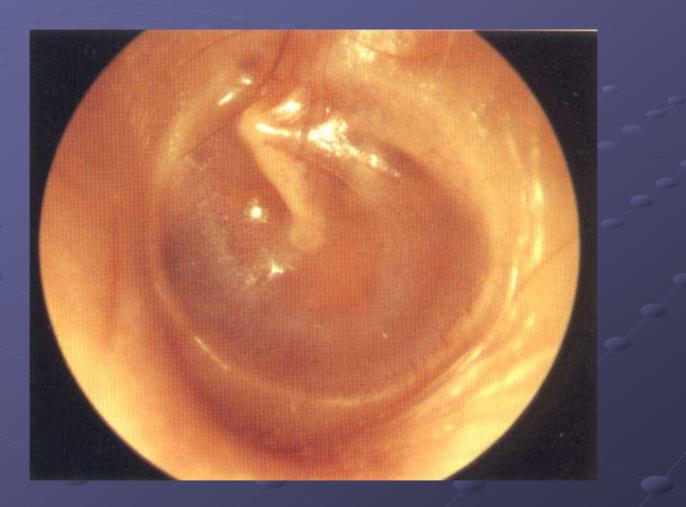

 Discoloured fluid behind T.M
 TM retracted

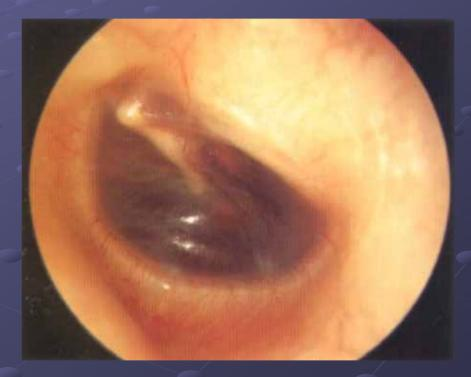

 Discoloured fluid behind T.M
 TM retracted

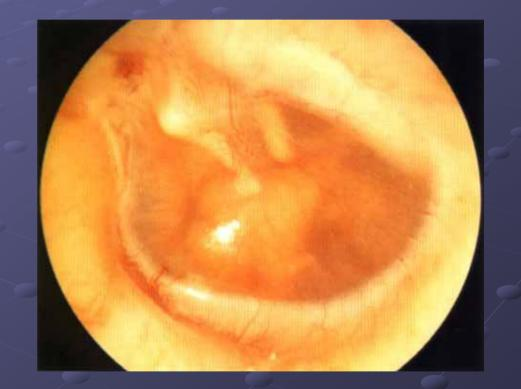

#### Air bubble in ME fluid

TM inflamed (a bit)Air-fluid level

# Pneumatic Otoscopy:

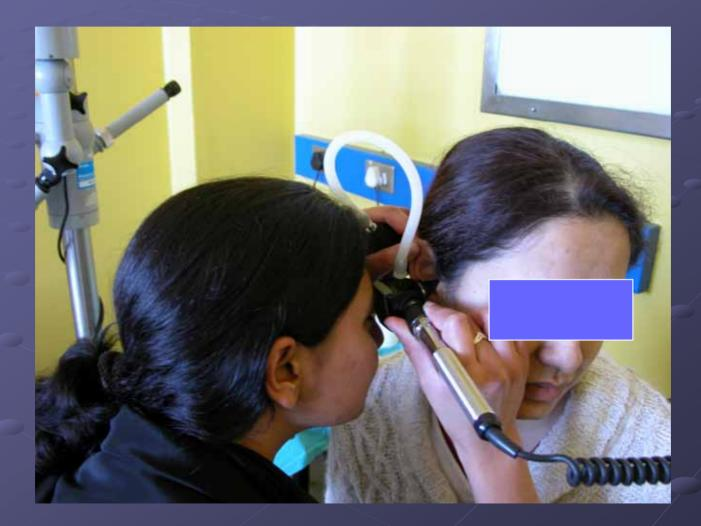

## Tympanometry:

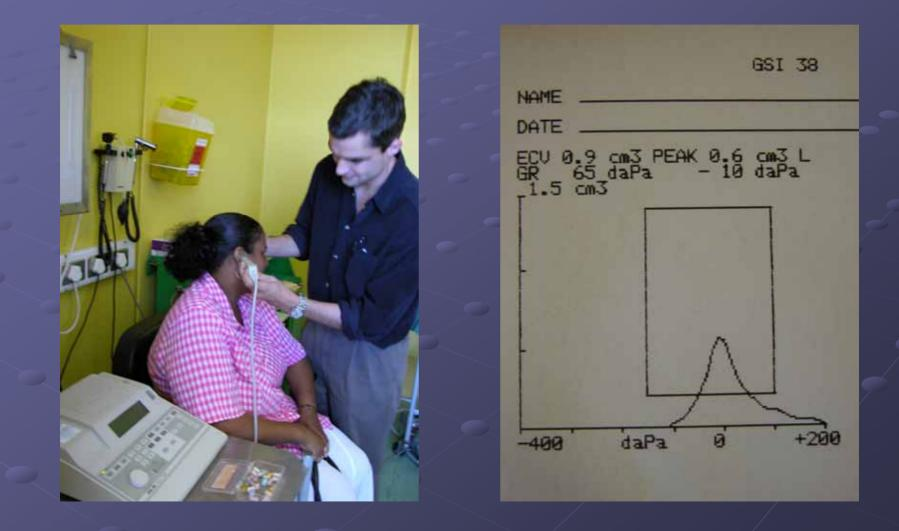

#### Consequences of OME:

- Moderate conductive hearing loss
- Speech delay
- Anatomical changes of eardrum longterm?
- Recurrent otitis media
- Maternal insomnia

## Natural history of OME :

~ 50 % resolve in 2 months

#### Treatment of OME:

Reassure and wait
Grommets
?Hearing aids???

