The Stapedio-vestibular joint – "How to be fixed and movable at the same time".

The explanation lies in the architecture of the stapedio-vesitubular joint.

Prof. Claude Laurent will explain



The stapedio-vestibular connection looks different in different species

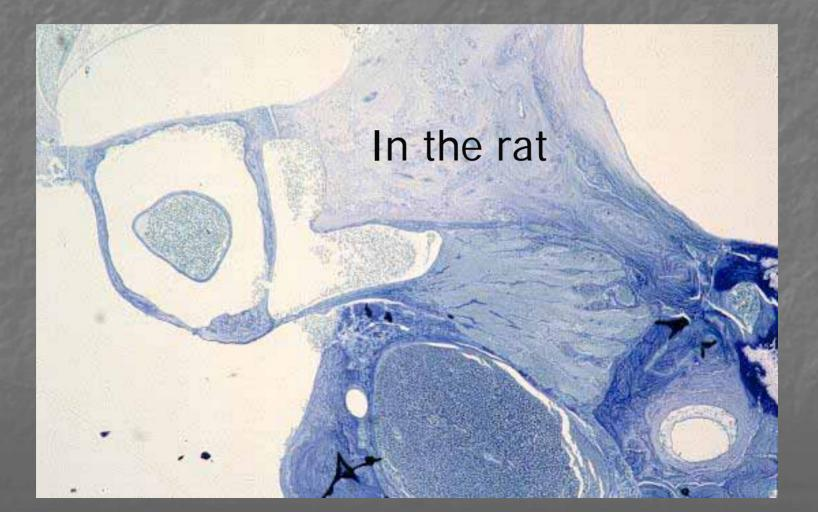

Syndesmosis or diarthrosis?

Syndesmosis – is a fibrous connection. *It is found in all children up to the age of 13 years.* Is also found in cats, dogs, sheep, rabbits and rats.

Diarthrosis is a synovial joint-cavity.

Is found is 30% of adult humans.

Is also present in guinea pigs, chincillas and in monkeys.

How does the oval window look in the majority of humans?

The stapedio-vestibular connection is usually (in 70% of the cases) a half-joint with a small joint cavity in the rear part facing the "processus pyramidalis" and a syndesmosis in the rest of the insertion of the stapes.

In the human there is never a true annular ligament!

Connective tissue components in the middle ear (studies in the rat)

A discovery of a high accumulation of hyaluronic acid around the stapes in the oval window//

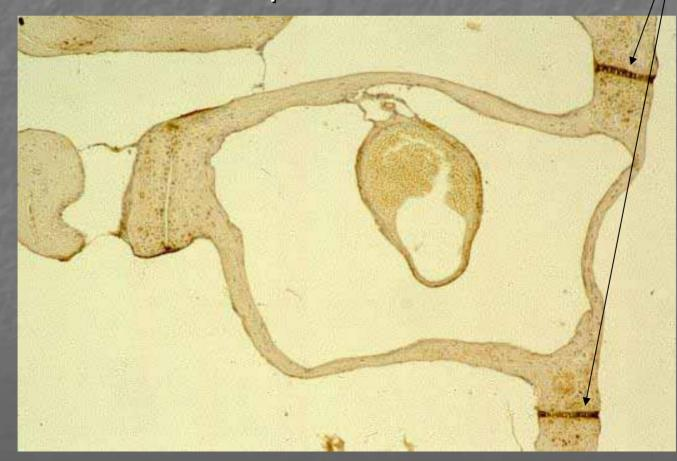

Histological examinations

- Paraffin sections stained with
- 1) A hyaluronic acid binding protein probe
- 2) Haematoxylin-Van Gieson
- 3) Mallory stain
- 4) Weigert 's elastin staining
- Plastic sections stained with
- 1) Toluidine blue and contrasted for electron microscopy

The stapedio-vestibular connection – toluidine blue

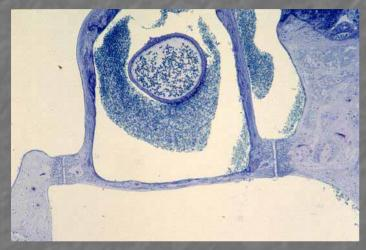

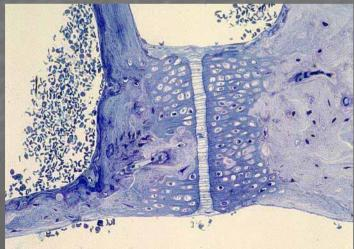

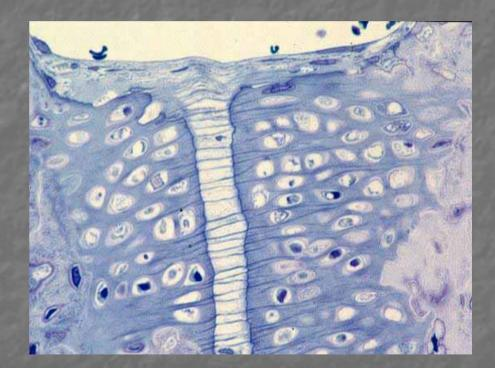

Ligaments are present on both sides – facing the middle ear and the vestibulum

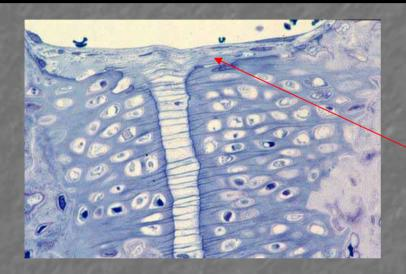

The ligament facing the middle ear is thick

The ligament facing the vestibulum is thinner than the one above

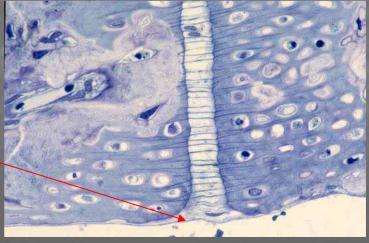

Hyaluronic acid – our best shock absorber, lubricant and a "bounce-trampoline"

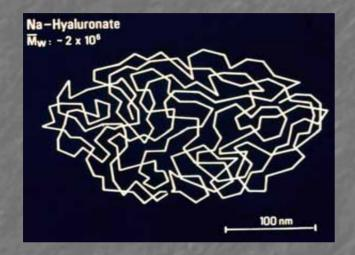



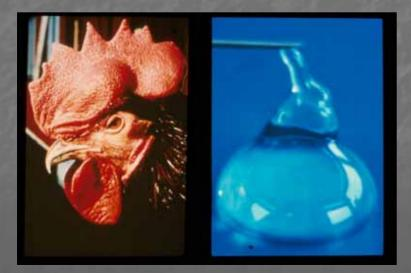



Hyaluronic acid in the incudostapedial joint

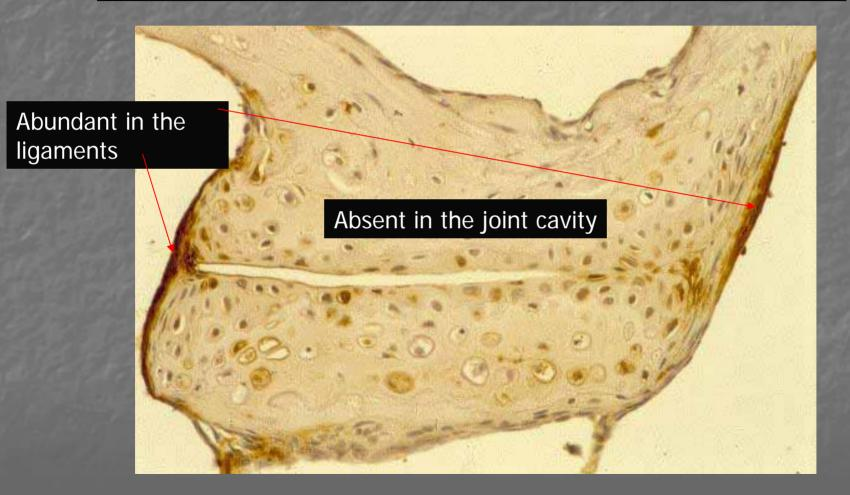

Hyaluronic acid in the oval window

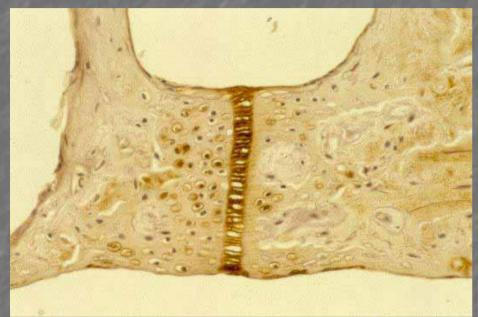

Present around chondrocytes in the cartilage and in the ligaments but "most abundant in the gap" — Scattered between the fibres in the gap between the cartilages

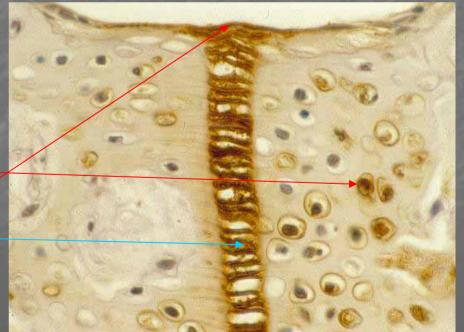

Van Gieson – mature collagen is red

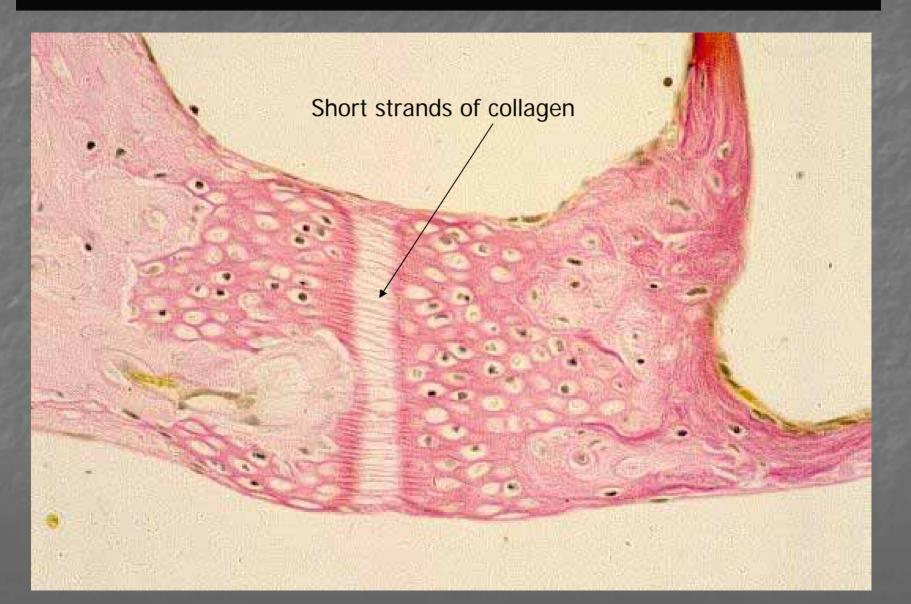

Mallory – collagen is blue and elastin is stained in weak red

The ligamnets are elastic

Short collagen fibres stabilize the stapes

Weigert 's elastin staining

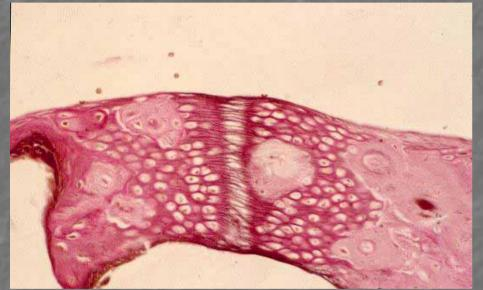

Elastin fibres have black or brown staining

It is notable how far into the cartilages that the elastic fibres extend – almost as a network with deep anchoring sites between the chondrocytes

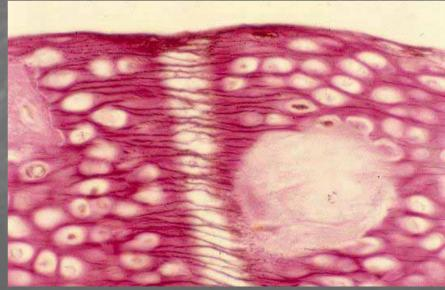

Dis-articulated and luxated stapes with 1 - 3 months observation time

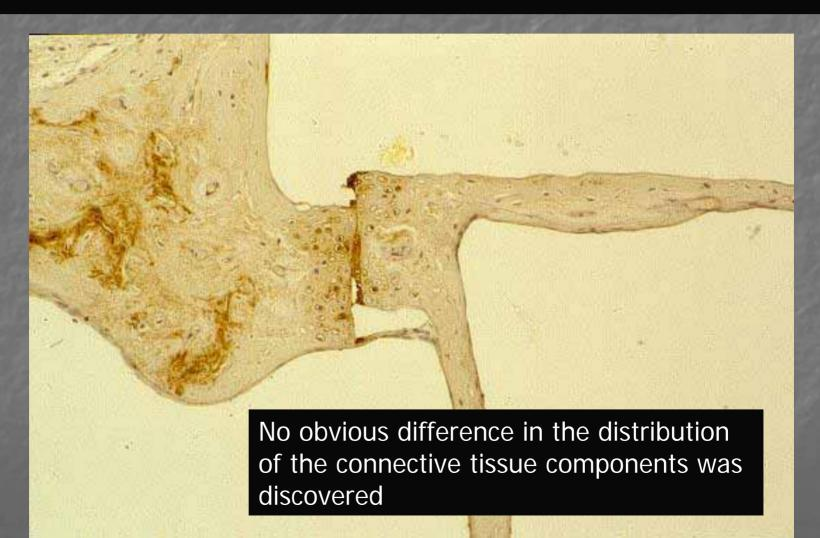

Electron microscopy for studies of the elastic fibres



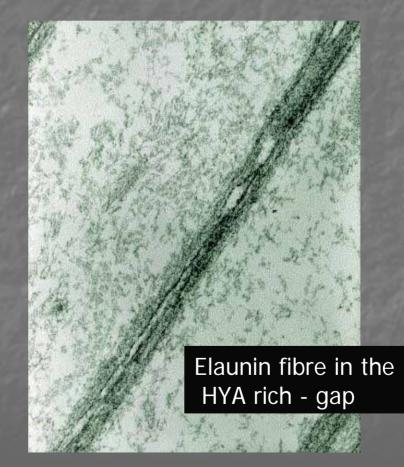

More electron microscopy

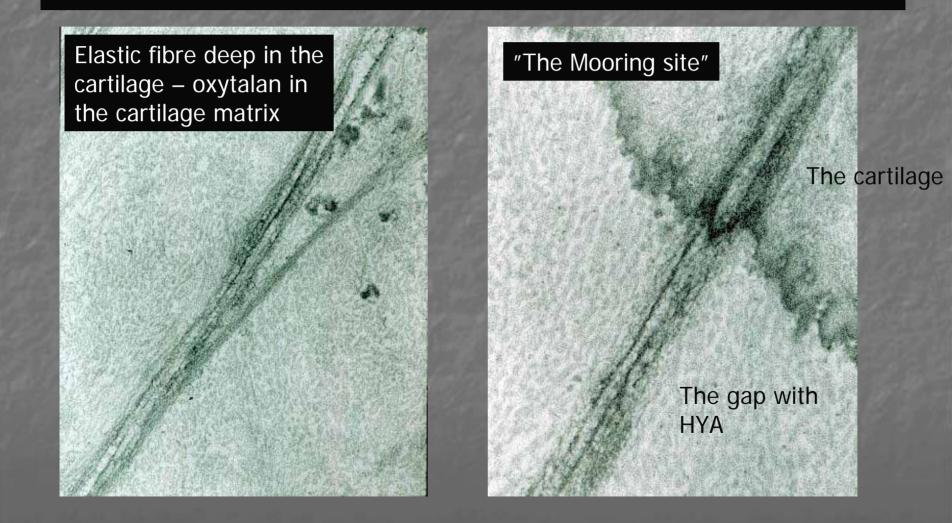

The key to the "mystery of the stapes insertion"

- A hanging mooring with long elastic fibres
- A stabilization by short collagen fibres
- An anchoring deep into the cartilage on both sides of the gap
- "A floating situation" due to a visco-elastic positioning of the stapes with abundant hyaluronic acid in the gap between the fibres
- Two stabilizing ligaments on the inner and outer surfaces
- Most probably there is a continuous turn-over of the different connective tissue components in realation to the actual needs

The most important findings

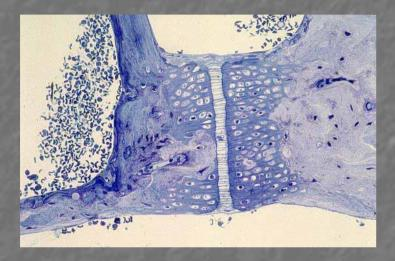

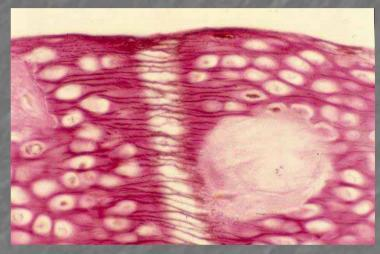

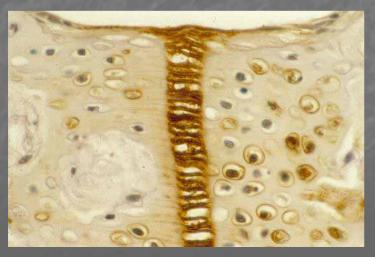

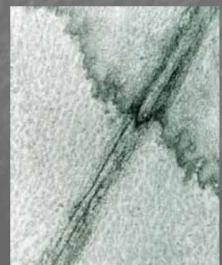

Thanks for the attention – and for not falling asleep!



